

International Journal of Scientific Research and Reviews

An update on Techniqueto Improve clinical photography while controlling errors in orthodontics.

Ningombam Robinson Singh^{1*}, Dinesh Kumar Bagga², Hiten Kalra³, Poonam Agrawal⁴, Disha Sirohi⁵ and Ritika Gupta⁶

^{1,2,3,4,5,6}School of Dental Sciences, Department of Orthodontics and Dentofacial Orthopaedics, Sharda University, Greater Noida, Plot No-32,34, Knowledge Park –III, U.P -201306, India

¹Email:Id. rningombam@gmail.com, Mb -7085934757

²Email Id. dineshkumar.bagga@sharda.ac.in, Mb-7982469219

ABSTRACT

In current years, clinical photography has grown to become a very important diagnostic aid and proper permanent time-linked clinical record which are not only used for diagnosis and treatment planning but also for communicating with the patients about the existing problems, available treatment options and visualization of end results by using various software meant for showing predictable changes with the treatment. Moreover, the treatment progress can also be visualized with sequential photographs during various stages of treatment. Digital photography can have numerous impacts on our dental practice. Photographs can teach patients and improve case acknowledgment, impart shade to the dental lab, and improve patients' certainty following treatment. Though, there are numerous possible causes of errors while getting these records. Photographs of insufficient quality may distort the initial illness of the patient, may record dental anomalies and defects incorrectly, or may inaccurately replicate the progress. This paper is an attempt to feature anupdate on techniques to improve clinical photography of the causes of error in every-day clinical tasks and best-practices for getting proper high-quality photographic records in a clinical setup.

KEYWORDS: Clinical record, digital photography, sources of errors, photography in Orthodontics

***Corresponding Author**

Dr. Ningombam Robinson Singh

Department of Orthodontics and Dentofacial Orthopaedics

School of Dental Sciences

Sharda University, Greater Noida, Uttar Pradesh-201306, India

Email: rningombam@gmail.com, Mob No-7085934757

INTRODUCTION

Clinical digital photographs acquired pre, mid and post orthodontic treatment form an important portion of the patients' records.¹When captured correctly, dental photographs will provide more correct evidence about malocclusion and possible treatment options than any other clinical record.²The errors most often encountered in clinical photographs can be distributed hooked on double groups. The first group comprises of errors that result from an inappropriate selection of photographic equipment-the camera, lens, flash, backdrop, and auxiliary equipment such as mirrors and retractors.¹ The second group of errors comprises incorrect patient-operator positioning. Why we shot orthodontic photographic records? Case records (photo documentation), Complement additional orthodontic records, Significant clinical and lawful role, From a diagnostic opinion of examination, Case demonstrations to study clubs and former groups, Academic investigate, Guidance of staff and students, Journals, Patient instruction, Pre-surgical planning, and post-operative analysis.³Hence, this paper provides an overview of the causes of error in clinical digital photography in every-day clinical practice and best-practices for achieving proper high quality photographic records in a clinical setup.

NEED FOR STANDARDIZATION

Shaffer stated in 1936^{4,5}, "A review of the orthodontic illustrations in our orthodontic and dental journals disclosed that they need a surprisingly small share of standardized images of orthodontic patients. One has to study the before-and-after images used as illustrations in our textbooks and journals to comprehend the requirement of additional standardization"

LINEAR SCALE

The clinical pictures must constantly be magnified in well-ordered and standardized manner. This principle was definitely recognized in what is called the '**Westminster scales**', summarized in Table:1 for recording the assessments of various body elements. The scales check with main magnification on the film itself, and employ to taking pictures using a 35mm camera.⁵

Table: 1 The Westminster Scale Percentages

Normal adult magnification ratios	View ratio
Full length	1:50
Head & neck	1:10
Face	1: 8
Both hands	1: 10
Single hand	1: 5
Single eye	1: 2

The best thanks to standardize measure is to usage a lens that's marked with copy percentages on the barrel. The lens is arranged to a precise magnification percentage and focusing is achieved by moving the whole camera back and forward.⁵

COMMON CAUSES OF ERRORS/ MISTAKES IN CLINICAL DIGITAL PHOTOGRAPHY

- A. Apparatus and technical faults due to incorrect choice or utilization of device involving the camera, lens, flash, retractors, mirrors. ^{1,6}
- B. The Error re-counts to some recording and includes incorrect positioning of the subjects.

1) Camera

Orthodontics photography may be a role procedure of macro photography. Macro photography is wherever you are taking careful pictures of small things. so you may want a specialized camera capable of taking sensible macro photography i.e DSLR (digital single-lens reflex) which is extremely modifiable and may be created to be excellent for orthodontics photography. Correct camera emphasis is very essential, with extra-oral images taken in portrait mode and intra-oral images taken in landscape method. To let direct evaluation of images acquired at totally different time's reliable magnification of pictures is needed.



Figure 1: Portrait



Figure2:Landscape

1) Lens

The standard lens of a camera provides a field of view just like that of the naked eye. A macro lens permits you to require sharp, detailed, close-up images of small subject. However, a dedicated Macro lens attached to a DSLR camera provides even better close-up pictures mainly through higher definition and accurate focus, and is by far the superior choice.^{3,6,7}The lens required for dental taking pictures may be a Macro lens by a focal length of 85-105mm.

Point flash once used for clinical image, often manufacture distracting shadows, which can hinder necessary details (Fig 3). These is avoided by employing a ring flash (Fig 5:) that removes shadows by permitting an additional uniform distribution of light during extra and intra –oral photographs consequently improving the quality of the pictures.

2) Flash



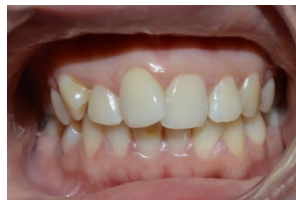

Figure3:Problem with point flash even with diffuser



Figure 4: Point flash



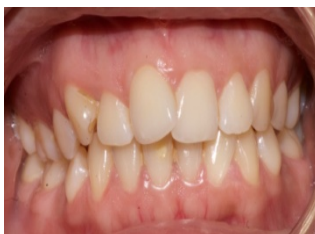

Figure 5: Distracting shadow is avoided



Figure 6: Ring flashby employing a ring flash

4. Retractors

Cheek retractors such like plastic ones are suitable for retracting the cheeks while taking intraoral images. The single ones help more in retraction than the double ones. Lip retractors are helpful to keep the lip away once the front teeth have to be snapped or for snapping mirror photos of the occlusal surfaces.^{6,8}

Cheek retractors

- Wider end of the cheek retractors is used
- Assistant ought to hold each retractors propulsion them both from the sides, and frontward.

- By propulsion the lips forwards, towards the creative person it makes it simpler for the patient to bite along in occlusion and retract the soft tissue away from the teeth.
- Use the smaller end of the larger retractor.
- The photographer must hold it & pull it 4-5mm distally and away from the teeth so that the distal of first molar is taken.⁹
- The assistant holds the wide end of the cheek retractor on the opposite side

5. Mirrors

- Glass mirrors with front-silvered are best suited
- Long-handled, front-silvered mirrors, rhodium glass mirrors- perfect apparatus for dental photography.



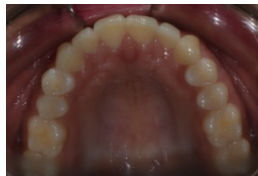

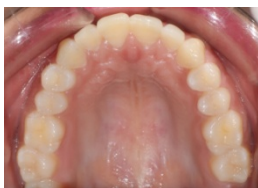

Figure 7: The top one includes a ghost image from stainless steel mirror and image from rear silver (Bottom) shows sharp image

PROBLEMS RELATED TO DIGITAL PHOTOGRAPHY

1. Depth of field.
2. ISO speed
3. Shutter speed
4. CCD and CMOS problem.

1) Depth of field

- A camera's aperture setting determines the depth of field and variance over which objects looks in sharp focus.¹⁰
- When taking an intraoral frontal shot (Figure 8 &9) that needs a large depth of field since as when you want all the teeth from incisors to molars in focus-use a narrow aperture, like f-25.



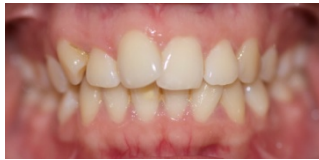

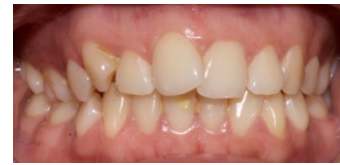

Figure 8: Wide Aperture f/2.8 - low f-stop number Figure 9 : Narrow Aperture f/25 - high f-stop number large depth of field

2) ISO SPEED

- The ISO speed regulates in what way sensitivity of the camera is toward received light. A lesser ISO speed is practically always suitable; subsequently higher ISO speeds intensely increase picture noise.

3) Shutter speed

- .Shutter speed suggests to the length of your time throughout that the shutter is open given as a fraction of a second. (1/60,1/120 etc)
- Faster shutter speeds freeze the act as there is less chance for the camera to move.
- Good photography involves an equilibrium amongst shutter speed and aperture that controls the quantity of light coming into the lens.

4) CCD and CMOS problem

- CCD (charge-coupled device) and CMOS (complementary metal-oxide semiconductor) image devices
- Even when the lenses on the digital cameras are never changed dust can still eventually acquire on the CCD of the cameras.
- This may get as tiny black spots, at an exact promotion on intra- and extra-oral images



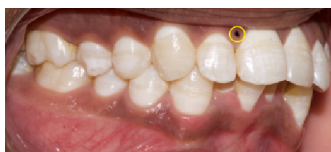

Figure10: Hairs and dirt particles eventually get on the CCD

Suggested camera settings in clinical photography^{10,11,12}

- It is recommended to use manual settings to take perfect photographs
 - Shutter speed – 1/125
 - ISO – 100-200
 - Mode – M
 - Aperture for Extra-oral – f-8 to f-11
 - Aperture for intra oral – f 25- f-32
 - Aperture for mirror view – f-19 to f-16

B) POSITIONING MISTAKES/ERRORS-

Together the patient & also the doctor are required to be arranged in a correct manner, in a standardized way, to produce good photographs.

Extra-Oral Photographs

Frequently seen features of a lowly extra-oral shooting comprise –



Figure11: The photograph acquired in landscape



Figure12: Wrong magnificationorientation



Figure13:Excessively showing of the patient's body in the image



Figure 14: Formation of a dark shadow in background



Figure15: Errors caused by failure to adjust Frankfort plane



Figure 16: Forget to removes glasses

Errors with profile shots include-



Figure 17: Patient posing with extreme leaning of the head forwards or backwards



Figure 18: Patients with long hair coming on face



Figure 19: Region of interest is not fully included.



Figure 21: Disruptions in the form of jewelry



Figure 20 : Background noise

In what way to minimize these errors-

- A. The head must be in the natural rest position, alongside their eyes stable horizontally¹³(Fig 22).
- B. The right aspect of the face must be distinctly visible with no hindrances like caps, hair, jewelry or scarfs.^{5,8,12}
- C. The aperture value for extra oral photographs should be set to a least e.g. F8 is frequently a suitable setting.³



Figure 22: Extra oral portrait photographs

Intra-oral photographs Common errors include –



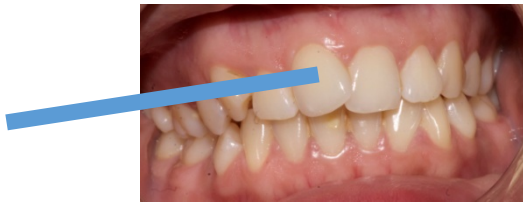

Figure 23: Canted occlusal planes



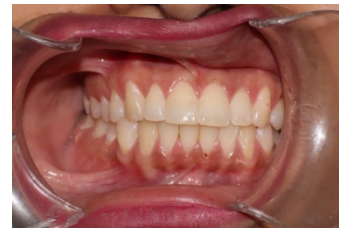

Figure 24: Incorrect choice and usage of retractors



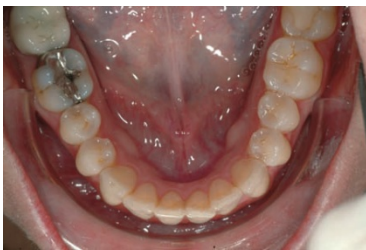

Figure 25: Saliva is not suctioned



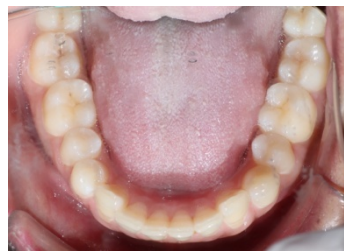

Figure 26: The tongue has not been retracted before the photograph is taken

A suction will be accustomed eliminate saliva before taking every photograph



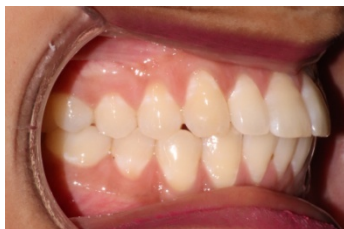

Figure 27: Dark buccal passages



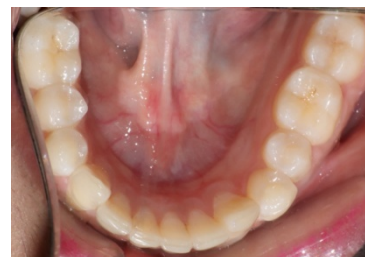

Figure 28: Failure to visualize distal side of first molar teeth



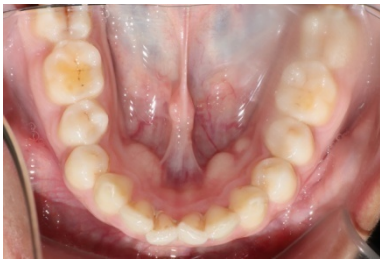

Figure 29: Fogging up of the mirror



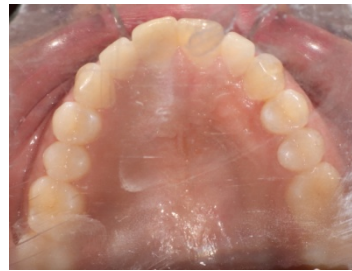

Figure: 30 Stainless steel mirror with scratch

When taking occlusal "mirror" photographs, heating the mirror earlier to insertion prevents "fogging" of the mirrors.⁹



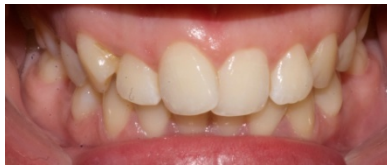

(a)



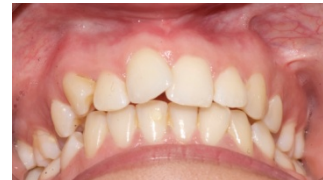

(b)

Figure 31 (a &b): Camera is not positioned correctly in center



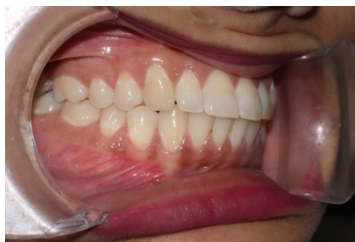

Figure 32: Incorrect choice and use of retractor



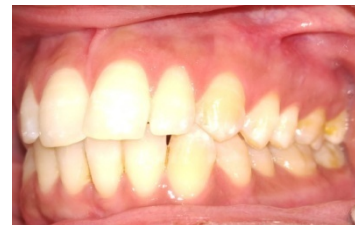

Figure 33: First molar not visible

POSITIONING ERRORS

Problems is also encountered wherever there's a height distinction between the patient and also the practitioner. This drawback will be resolved by obtaining the patient or the practitioner, that ever is suitable, to square on a platform to lift them to the identical height.^{1,6}

CONCLUSION.

Clinical photography has remained an important and integral part of every field of dental specialties and has become a very valuable resource. pictures are often simply obtained using the right instrumentation, correct settings and also the simplest techniques, thereby increasing the possibilities of getting high-quality pictures. Knowledge of entirely doable mistakes in extra- and intra-oral clinical photography can increase the probabilities of exploit high quality pictures This

article provides with the basics that a medical practitioner desires or rather should grasp before he indulging into the attention-grabbing world of digital clinical photography.

Sources support and sponsorship

Nil.

Conflicts of interest

Nil.

REFERENCES

1. McKeown H, Murray A, Sandler P. How to avoid common errors in clinical photography. *Journal of Orthodontics*. 2005;32(1):43-54.
2. Anna Kataoka: Common Mistakes in Clinical Photography and How to Prevent Them the *Journal*: spring 2017;18-20.
3. A Nayak. Clinical photography: A to Z APOS Trends Orthod 2017;7: 19-28.
4. R.Sreevatsan ,Koshi Philip, Elbe Peter, Kanwar Singh, Manvendra Singh Gahlot. Digital Photography in General and Clinical Dentistry- Technical Aspects and Accessories. *International Dental Journal of Student's Research*, January – March 2015;3(1):17-24.
5. Abhilasha R, Ramesh B, Hegde C, Hemanth M, Sharmada BK. Errors in clinical photography. *IOSR J Dent Med Sci*. 2016 Mar;15(3):4-13.
6. J Sandler, A Murray; Digital Photography in Orthodontics. *Journal of Orthodontics*, Vol 28,2001, p.197-201.
7. Nayler J R. Clinical Photography: A Guide for the Clinician. *J Postgrad Med* 2003;49: 256-62.
8. *Orthodontic Pearls: A Selection of Practical Tips and Clinical Expertise*; Eliakim Mizrahi. (2004) Taylor & Francis Group. (Chapter 4: Orthodontic Photography, by PJ Sandler, AM Murray).
9. Panchali Batra, Tulika Tripathi, Priyank Rai, Anup Kinase. Clinical photography in the orthodontic office. *J Clin Orthod*. 2011Oct;10: 569-78.
10. Ahmad. Digital dental photograph; *British Dental Journal* 2009;207(2):63-9
11. A Nayak. Clinical photography: A to Z APOS Trends Orthod 2017;7: 19-28.
12. Jonathan Sandler Alison Murray. Clinical Photography in an Orthodontic Practice Environment -Part 1. *Ortho Update* 2010; 3: 75–80.
13. Claman L, Patton D, Rashid R. Standardized portrait photography for dental patients. *Am J Orthod Dentofacial Orthop*. 1990;98(3):197-205.